

Clinical Image

ISSN: 2455-8702

Gingival Recession

Hans Ulrich Brauer*

Dentistry & Oral Surgery, Oral Surgeon, Germany

*Corresponding author: Dr. Hans Ulrich Brauer, Dentistry & Oral Surgery, Oral Surgeon, Germany, Tel: +49-176-84165243; E-Mail: info@dr-brauer-ma.de

Received: 16 November, 2014; Accepted: 11 December, 2014; Published: 13 December, 2014



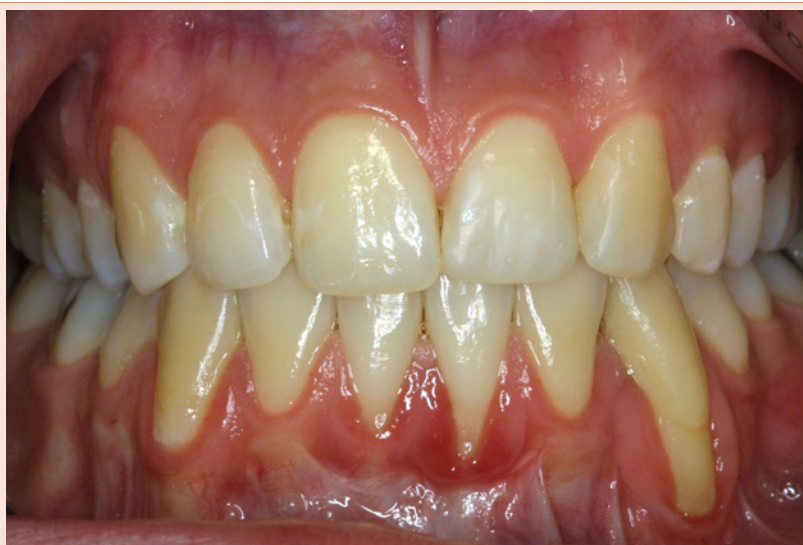

Copyright: © 2015 Brauer HU. This is an open-access article distributed under the terms of the Creative Commons Attribution License, which permits unrestricted use, distribution, and reproduction in any medium, provided the original author and source are credited.

Citation: Brauer HU (2015) Gingival Recession. *Imaging J Clin Med Sciences* 2(1): 001. DOI: 10.17352/2455-8702.000015