

Shinji Makino\*

Department of Ophthalmology, Jichi Medical University, Shimotsuke, Tochigi, Japan

Dates: Received: 09 December, 2014; Accepted: 02 February, 2015; Published: 04 February, 2015

\*Corresponding author: Shinji Makino, MD, Department of Ophthalmology, Jichi, Medical University, 3311-1 Yakushiji, Shimotsuke, Tochigi 329-0498, Japan, Tel: + 81-285-58-7382; Fax: + 81-285-44-8365; E-mail: makichan@jichi.ac.jp

www.peertechz.com

ISSN: 2455-1414

## Case Report

## Posterior Polar Hemispheric Choroidal Dystrophy

## Introduction

The term “posterior polar hemispheric choroidal dystrophy” was first used by Yannuzzi to describe the annular, hemispheric loss of retinal pigment epithelium and choriocapillaris [1]. Since then, there have been no further reports on this rare condition.

## Case Report

A 71-year-old Japanese woman presented with gradual deterioration of the visual fields in both eyes for the past five years. She did not have a history of previous ocular or systemic illnesses. There was no family history of a similar disease. Best corrected visual acuity was 0.8 and 0.9 in her right and left eyes, respectively. The fundi showed bilateral symmetrical annular bands of depigmentation beginning at the lower part of the optic disc that passed along the course of the lower temporal vessels leading to increased visibility of the choroidal blood vessels (Figure 1). Bone spicule pigmentation of the retina was absent, and there was no evidence of narrowing of the retinal blood vessel. Fundus autofluorescence imaging (Heidelberg Retina Angiograph 2; Heidelberg Engineering, Heidelberg, Germany) showed clearly defined hypofluorescent areas that corresponded to the aforementioned lesions (Figure 2). Automated perimetry (Humphrey Field Analyzer model 750; Humphrey Instruments, Inc, Dublin, California) revealed an incomplete ring scotoma that corresponded to the above lesions (Figure 3).

## Discussion

Posterior polar hemispheric choroidal dystrophy is characterized



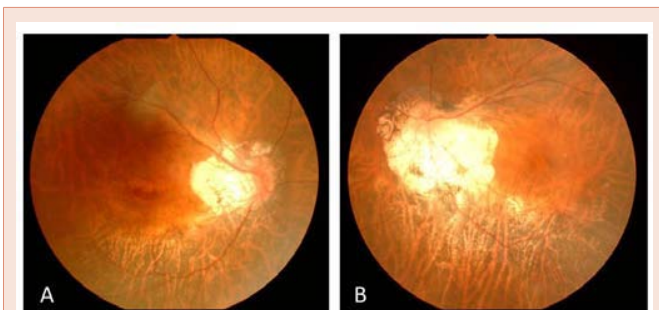

**Figure 1:** Right (A) and left (B) fundus photographs showing bilateral symmetrical annular bands of depigmentation beginning at the lower part of the optic disc that pass along the course of the lower temporal vessels.



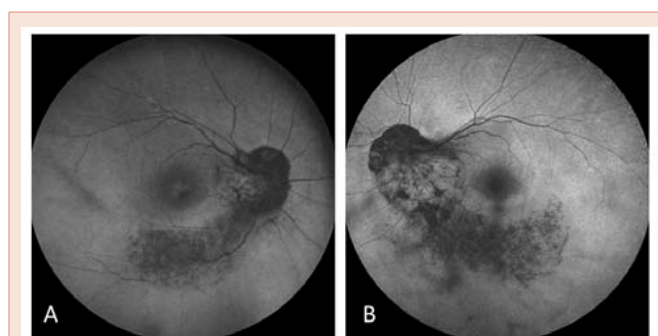

**Figure 2:** Right (A) and left (B) fundus autofluorescence images showing bilateral symmetrical hypofluorescent areas.



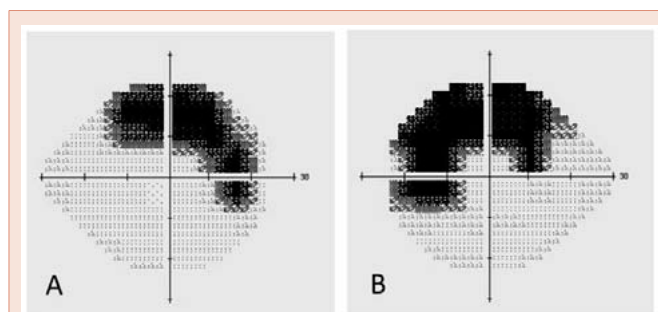

**Figure 3:** Right (A) and left (B) visual fields showing an incomplete ring scotoma as indicated by the black shaded regions.

by annular, hemispheric loss of retinal pigment epithelium and choriocapillaris. There is visual field loss that corresponds to the choroidal atrophy. This rare condition was most readily detected with the fundus autofluorescence images.

The case presented herein has many findings that are consistent with those described by Yannuzzi as posterior polar hemispheric choroidal dystrophy [1].

The differential diagnosis of this condition included pericentral retinitis pigmentosa [2], pericentral pigmentary retinopathy [3], pericentral retinal dystrophy [4], circinate choroidal sclerosis [5], annular choroidal sclerosis [6], choroidal sclerosis [7], and central areolar choroidal dystrophy [8].

Patients with pericentral retinitis pigmentosa may present with slight central or night vision difficulty and occasional awareness of peripheral vision loss [2]. Examination of the fundus typically reveals midperipheral retinal pigment epithelial attenuation or bone spicule



pigmentation, a normal appearing disc and macula, minimal retinal arteriolar narrowing, and a normal appearance to the far periphery. An annular scotoma, corresponding to the region of retinal pigment epithelium attenuation or bone spicule pigmentation, is a common finding. However, in this present case, she did not complain night blindness. In addition, there was no evidence of bone spicule pigmentation and retinal arteriolar narrowing.

Choroidal sclerosis is a term used to describe a group of genetically heterogeneous retinal dystrophies that share a common funduscopy phenotype of scalloped, well-circumscribed, and confluent chorioretinal atrophic lesions that extend beyond the macula [7]. The term choroidal sclerosis was initially coined because of the sclerotic appearance of the choroidal blood vessels, which frequently appear white or light yellow. However, histologic studies have shown the term to be a misnomer because the principal abnormality is the loss of choriocapillaris, retinal pigment epithelium, and the outer retina in the absence of abnormal sclerotic changes in the choroidal vasculature. Circinate choroidal sclerosis and annular choroidal sclerosis are rare forms of choroidal sclerosis that are limited to a circular or annular area around the macula. Interestingly, posterior polar hemispheric discoloration showed in this present case.

Central areolar choroidal dystrophy is a hereditary retinal disorder that affects the macula, resulting in progressive and usually profound visual loss [8]. The hallmark feature of the disorder is a well-defined atrophy of the retinal pigment epithelium and the choriocapillaris involved the fovea. In contrast, foveal sparing showed in this present case.

My findings were based on a single case of posterior polar hemispheric choroidal dystrophy, and further studies with additional cases are necessary.

### Conflict of Interest

The author has no financial or proprietary interests related to this paper.

### References

1. Yannuzzi LA. Posterior polar hemispheric choroidal dystrophy; in Yannuzzi LA (ed): *The Retina Atlas*. Saunders, 2010, pp 85.
2. Sandberg MA, Gaudio AR, Berson EL. Disease course of patients with pericentral retinitis pigmentosa. *Am J Ophthalmol* 2005; 140: 100-106.
3. Traboulsi EI, O'Neill JF, Maumenee IH. Autosomal recessive pericentral pigmentary retinopathy. *Am J Ophthalmol* 1988; 106: 551-556.
4. Grøndahl J. Pericentral retinal dystrophy. *Acta Ophthalmol (Copenh)* 1987; 65: 344-351.
5. Schocket SS, Ballin N. Circinate choroidal sclerosis. *Trans Am Acad Ophthalmol Otolaryngol* 1970; 74: 527-533.
6. Chopdar A. Annular choroidal sclerosis. *Br J Ophthalmol* 1976; 60: 512-516.
7. Hwang JC, Kim DY, Chou CL, Tsang SH. Fundus autofluorescence, optical coherence tomography, and electroretinogram findings in choroidal sclerosis. *Retina* 2010; 30: 1095-1103.
8. Smailhodzic D, Fleckenstein M, Theelen T, Boon CJ, van Huet RA, et al. Central areolar choroidal dystrophy (CACD) and age-related macular degeneration (AMD): differentiating characteristics in multimodal imaging. *Invest Ophthalmol Vis Sci* 2011; 52:8908-8918.

**Copyright:** © 2015 Makino S. This is an open-access article distributed under the terms of the Creative Commons Attribution License, which permits unrestricted use, distribution, and reproduction in any medium, provided the original author and source are credited.

**Citation:** Makino S (2015) Posterior Polar Hemispheric Choroidal Dystrophy. *J Clin Res Ophthalmol* 2(1): 013-014. DOI: 10.17352/2455-1414.000010