







SSN: 2640-7973

DOI: https://dx.doi.org/10.17352/ad

Case Report

Contrary to expectation: Preserved renal function after using PD-1 Inhibitor Cemiplimab-rwlc in a kidney transplant recipient

Muhannad Leghrouz^{1*}, Svetomir N Markovic² and Aleksandra Kukla²

¹Department of Medicine, University of Florida, Gainesville, FL, USA

²Mayo Clinic, Rochester, MN, USA

Received: 30 August, 2022 Accepted: 07 September, 2022 Published: 08 September, 2022

*Corresponding author: Muhannad Leghrouz, MD, FASN, Department of Medicine, University of Florida, Room CG-98, Communicore Building, PO Box 100224, Gainesville, FL, 32610-0224, USA, Tel: +1 3477552080;

Fax: +1 352-627-4439;

E-mail: muhannad.leghrouz@medicine.ufl.edu

ORCID: https://orcid.org/0000-0002-5549-8753

Copyright License: © 2022 Leghrouz M, et al. This is an open-access article distributed under the terms of the Creative Commons Attribution License, which permits unrestricted use, distribution, and reproduction in any medium, provided the original author and source are credited.

https://www.peertechzpublications.com

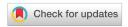

Introduction

The use of immune checkpoint inhibitors in transplant recipients with malignancy is associated with the risk of graft failure due to acute rejection. There is limited literature regarding the use of Cemiplimab-rwlc (Libtayo) in kidney transplant patients. Here we present a case of using Cemiplimab-rwlc (Libtayo), a Programmed Death receptor-1 (PD-1) blocking antibody for locally advanced and metastatic Cutaneous Squamous Cell Carcinoma (CSCC), in a kidney transplant recipient.

Case description

A 48 years old male patient with a history of End Stage Renal Disease (ESRD) secondary to Autosomal Dominant Polycystic Kidney Disease (ADPKD), received a 5/6 ABDR HLA mismatch living donor kidney transplant in May of 2016. He had class II DSAs (DSA to DR4 with MFI of 1975). He received Thymoglobulin induction and maintenance immunosuppression with Tacrolimus, MMF, and Prednisone. Protocol allograft biopsy at 2 years post-transplant showed Banff borderline acute cellular rejection. The patient continued on the same immunosuppression regimen at that time. At 2 years post-transplant, he was diagnosed with metastatic CSCC of the head & neck, HPV positive. Tacrolimus and Mycophenolate Mofetil (MMF) were discontinued and the patient was switched to Sirolimus. Treatment included the Mohs procedure, chemotherapy (paclitaxel/carboplatin/cetuximab) for 4 cycles, and radiation for 5 months. He had a good response to the cervical lymph nodes metastasis but had a minimal sustained

response to skull metastasis. Subsequently, he was switched from intratumoral 5-fluorouracil to intratumoral IL2 and was started on immunotherapy with cemiplimab (Libtayo). Prednisone was discontinued. He underwent excision of scalp lesion and right cortical mastoid metastasectomy while on the full dose of Sirolimus, which he tolerated well [1–5]. His kidney function remained stable throughout over 5 months follow-up period (Figure 1).

Conclusion

Literature reports a substantial risk of rejection in kidney transplant recipients who are treated with immunotherapy. However, as our case shows, Cemiplimab (Libtayo) a PD-1 inhibitor can be used with preserving allograft function

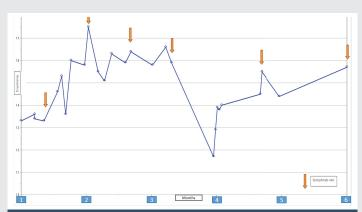

Figure 1: Kidney function remained stable throughout over 5 months follow up period.

009



on a Sirolimus-based immunosuppression regimen. More data is needed to guide clinicians and appropriately counsel patients regarding the risks and benefits of immunotherapy medications.

References

- Rossi E, Schinzari G, Maiorano BA, Esposito I, Acampora A, Romagnoli J, Stefani AD, Regno LD, Lancellotta V, Fionda B, Tagliaferri L, Peris K, Tortora G. Immune-checkpoint inhibitors in renal transplanted patients affected by melanoma: a systematic review. Immunotherapy. 2022 Jan;14(1):65-75. doi: 10.2217/imt-2021-0195. Epub 2021 Nov 9. PMID: 34751039.
- Lai HC, Lin JF, Hwang TIS, Liu YF, Yang AH, Wu CK. Programmed Cell Death 1 (PD-1) Inhibitors in Renal Transplant Patients with Advanced Cancer: A Double-Edged Sword? Int J Mol Sci. 2019 May 3;20(9):2194. doi: 10.3390/ ijms20092194. PMID: 31058839; PMCID: PMC6540260.

- Lebas E, Marchal N, Rorive A, Nikkels AF. Cemiplimab for locally advanced cutaneous squamous cell carcinoma: safety, efficacy, and position in therapy panel. Expert Rev Anticancer Ther. 2021 Apr;21(4):355-363. doi: 10.1080/14737140.2021.1876567. Epub 2021 Feb 7. PMID: 33554680.
- Orte Cano C, Van Meerhaeghe T, Tannous J, Lienard D, Van Gestel D, Cuylits N, Luce S, Carlot S, Le Moine A, Aspeslagh S, Del Marmol V. Advanced cutaneous squamous cell carcinoma of the head in two renal transplanted patients treated with cemiplimab. J Eur Acad Dermatol Venereol. 2022 Jan;36 Suppl 1:53-58. doi: 10.1111/jdv.17658. PMID: 34855244.
- Geidel G, Rünger A, Schneider SW, Gebhardt C. Value of cemiplimab in progressive metastatic cutaneous squamous cell carcinoma after kidney transplantation: a case report. J Eur Acad Dermatol Venereol. 2022 Jan;36 Suppl 1:49-52. doi: 10.1111/jdv.17732. PMID: 34855252.

Discover a bigger Impact and Visibility of your article publication with Peertechz Publications

Highlights

- Signatory publisher of ORCID
- Signatory Publisher of DORA (San Francisco Declaration on Research Assessment)
- Articles archived in worlds' renowned service providers such as Portico, CNKI, AGRIS, TDNet, Base (Bielefeld University Library), CrossRef, Scilit, J-Gate etc.
- Journals indexed in ICMJE, SHERPA/ROMEO, Google Scholar etc.
- OAI-PMH (Open Archives Initiative Protocol for Metadata Harvesting)
- Dedicated Editorial Board for every journal
- Accurate and rapid peer-review process
- $\begin{tabular}{ll} $ & & & \\ \hline \end{tabular} Increased citations of published articles through promotions \\ \end{tabular}$
- Reduced timeline for article publication

Submit your articles and experience a new surge in publication services (https://www.peertechz.com/submission).

Peertechz journals wishes everlasting success in your every endeavours.

010