International Journal of Clinical Endocrinology and Metabolism



Rana Kaya Doner¹, Sait Sager^{1*}, Fatma Arzu Gortan¹, Ozge Vural Topuz¹, Resit Akyel¹, Cihan Gündogan², Gamze Tatar², Serkan Teksoz³ and Kerim Sonmezoglu¹

¹Istanbul University Cerrahpasa Medical Faculty, Department of Nuclear Medicine, Turkey ²Istanbul Training and Research Hospital, Department of Nuclear Medicine, Turkey ³Istanbul University Cerrahpasa Medical Faculty, Department of Endocine Surgery, Turkey

Dates: Received: 26 August, 2015; **Accepted:** 10 October, 2015; **Published:** 14 October, 2015

*Corresponding author: Sait Sager, MD, Department of Nuclear Medicine, Istanbul University, Cerrahpasa Medical Faculty, Cerrahpasa, Fatih, Istanbul, Turkey, Tel: +90 212 414 3000/22984; Fax: +90 212 530 8055; E-mail: saitsager@yahoo.com

www.peertechz.com

Keywords: Thyroid cancer; Thyroglobulin; I-131 Scintigraphy; FDG PET/CT

ISSN: 2640-7582

Research Article

The Value of Positron Emission Tomography/Computerized Tomography Imaging in the Restaging of Differentiated Thyroid Cancers and Evaluation of its Association with Thyroglobulin Levels

Abstract

Purpose: Recently, there have been an increasing number of studies indicating that Florine-18 fluorodeoxyglucose (FDG) positron emission tomography/computed tomography (PET/CT) is a sensitive method in the evaluation of thyroid cancer. This retrospective study aims to assess the value of FDG PET/CT in the evaluation of thyroid cancer and determine the association between serum thyroglobulin (Tg) levels and FDG PET/CT.

Methods: We reviewed FDG PET/CT images of 104 patients with differentiated thyroid cancer (DTC) (28 men, 76 women) whose: (1) iodine-131 (¹³¹I) whole-body scanning (WBS) was negative but had elevated Tg levels or (2) Tg level was low, but showed abnormal findings using various imaging methods.

Results: The overall sensitivity, specificity, positive predictive value (PPV), negative predictive value (NPV), and accuracy of FDG PET/CT findings were found to be 95.92%, 87.27%, 87.04%, 96.00%, and 91.35%, respectively. The best Tg cut-off value was found to be 10.4 ng/ml. In the Tg level <10.4 ng/ml group, the sensitivity, specificity, PPV, NPV, and accuracy of FDG PET/CT were found to be 94.12%, 91.30%, 88.89%, 95.45%, and 92.50%, respectively. In the Tg level ≥10.4 ng/ml group, sensitivity, specificity, PPV, NPV, and accuracy of FDG PET/CT exams were found to be 96.88%, 84.38%, 86.11%, 96.43%, and 90.63%, respectively.

Conclusion: The best predictive Tg cut-off value for FDG PET/CT is not yet to be determined. Since FDG PET/CT can identify residual disease and metastatic foci in cases that lack the ability of ¹³¹I accumulation, it should be included in algorithms for DTC follow-up. FDG PET/CT seems to be valuable imaging method in the evaluation of patients with highly elevated serum Tg levels and abnormal lesions identified using different imaging modalities. Furthermore, it has potential utility in the elimination of active foci that are present, and in assessing optimal decision making during follow-up.

Introduction

Thyroid cancer accounts for 94.5% of new endocrine malignancies, is responsible for 65.9% of deaths from endocrine cancers, and has a slow progression with a long survival [1]. Although differentiated thyroid cancer (DTC) is generally curable with favourable prognosis and recurrences, local and distant metastases may occur over the years. As serum thyroglobulin (Tg) measurement is the most sensitive and specific biochemical method to determine persistent disease, it is the most valuable and routinely used tumour marker [2]. Serum Tg concentration is expected to be too low to measure following surgery or surgery combined with radioactive iodine (RAI) when a total thyroid ablation has been performed. At follow-up, Tg levels can be a better predictor of disease recurrence if thyroid-stimulating hormone (TSH)-stimulated or TSH-suppressed Tg levels become detectable.

Iodine-131 (¹³¹I) whole-body scanning (WBS) plays a significant role in the management of disease after ablation. Its sensitivity and specificity to demonstrate recurrences and residual disease are 50–90% and 80–100%, respectively [3]. ¹³¹I WBS can be used to identify tumour tissue that is likely to cause elevated Tg levels in patients with TSH stimulation or TSH suppression. In one study, a diagnostic ¹³¹I WBS yielded negative results in 15–50% of patients with elevated serum Tg levels [3]. Possible reasons why ¹³¹I WBS can be negative while Tg levels are high include: (1) Iodide trapping defects: Many molecules that are responsible for the uptake and organification of iodine such as sodium/iodide symporter protein, thyroid peroxidase, and pendrin, are defective in malignant thyrocytes [4]. Here, thyrocyte-specific functions are lost, decreasing the uptake of iodine [4]. (2) Loss of differentiation: It is known that roughly 33% of patients with DTC have less differentiated tumours and 1.8%

have anaplastic transformations. (3) Small-size metastases: Even if malignant thyrocytes have the ability to concentrate iodine, they may be too small in size to be detected scintigraphically [4]. (4) Improper preparation: Prior to ¹³¹I WBS, patients have to go through the preparation phase to increase RAI uptake in the cells. Improper preparation may yield false negative (FN) results [4].

Neck ultrasonography (USG) is the most sensitive imaging method in the assessment of on-going or recurrent disease in longterm follow-up. It is very frequently used in the management of patients with thyroid cancer because it is non-invasive, easy to apply, and is an inexpensive imaging method. Often, ultrasonography is specifically utilized in the investigation of local recurrence, lymphatic involvement, and in the postoperative period for the determination of residual thyroid tissue. Although USG is the only imaging modality for control in patients with low-level serum Tg during follow-up, it has to be the first choice to investigate local recurrence and lymph node metastases noting increase in Tg levels [5]. Patients with detectable Tg values and 30 mIU/L TSH levels, but no 131 WBS uptake, should be evaluated with sophisticated imaging methods. These methods include Tl-201, Tc-99m MIBI, Tc-99m-tetrofosmin, computed tomography (CT), magnetic resonance imaging, or scans with radiopharmaceuticals such as florine-18fluorodeoxyglucose (18FDG) [6,7].

Numerous studies have shown that ¹⁸FDG has the highest sensitivity [6,7]. It has been demonstrated that ¹⁸FDG positron emission tomography (PET)/CT has a 92% positive predictive value (PPV) for establishing the foci of recurrence/metastases when serum Tg levels increase, and it has a 93% negative predictive value (NPV) for excluding the disease when Tg levels are lower [8]. F-18FDG PET is the metabolic imaging modality that has been increasingly used in clinical practice. This method has routinely been applied in various cancers with pinpoint accuracy. In recent years, ¹⁸FDG PET has become a common imaging modality for thyroid cancer patients with a positive Tg test and negative 131I results. Pioneering studies have demonstrated that 131 I WBS and 18FDG PET imaging play a complementary role in the detection of tumour recurrence and metastases [9]. The sensitivity of ¹⁸FDG PET imaging alone to detect metastases in patients with DTC was 50%, while that of ¹⁸FDG PET together with ¹³¹I was 95% [6]. An inverse relationship was detected between uptake of 131 I and that of 18FDG, in metastases. It was suggested that 131I uptake continued to exist in DTC metastases and that ¹⁸FDG accumulation was low. However, dedifferentiated metastases and diminished 131I accumulating capacity could be visualized by ¹⁸FDG, demonstrating higher metabolic activity.

Consistent with this inverse relationship, the so-called "flip-flop" model was first described by Feine et al. and ¹⁸FDG PET/CT has been reported to contribute to cases with positive serum Tg levels and negative ¹³¹I results [6,10]. Our study population consisted of thyroid cancer patients with negative ¹³¹I WBS findings. However, Joensuu and Ahonen reported that some metastases accumulated both ¹⁸FDG and ¹³¹I imaging [11]. Hung et al. have shown that in some recurrent or metastatic cases of DTCs, incidental focal uptake of ¹⁸FDG and iodine can be found. Therefore, in order to optimize the detection of disease sites, both methods have to be used together and the sensitivity can be increased up to 95% [12].

It is possible that the same patient may have multiple metastatic

foci with varying degrees of differentiation, therefore, some foci show ¹³¹I uptake while the others do not. ¹⁸FDG PET/CT is more efficacious in situations where the necessary measures can be taken prior to RAI-negative metastases developing and promoting metastatic disease [13]. A number of studies have emphasized that ¹⁸FDG PET/CT findings can be significant when Tg measurements are ≥10 ng/ml [5,14]. Additionally, in the revised American Thyroid Association (ATA) guidelines, the sensitivity of ¹⁸FDG PET/CT to detect recurrence/metastatic disease is as low as 11–13% when Tg levels are <10 ng/ml [5]. The aim of this study was to identify the value of ¹⁸FDG PET/CT in re-staging DTC, and to evaluate the association between serum Tg levels and ¹⁸FDG PET/CT in DTC patients with: (1) a negative diagnostic 131I WBS and elevated Tg or (2) lower serum Tg levels, but abnormal findings detected by other imaging modalities.

This study was a retrospective study and it was accepted by institutional ethical committee. The aim of this study is from a retrospective observation of the results of FDG PET/CT to find the cut-off value of thyroglobulin in the restaging of differentiated thyroid cancers.

Materials and Methods

We retrospectively analysed 104 patients (76 women and 28 men) with histopathologically proven DTC after total thyroidectomy and radioiodine ablation between April 2007 and September 2012. ¹⁸FDG PET/CT images were evaluated retrospectively. Inclusion criteria for the present ¹⁸FDG PET/CT study were elevated serum Tg levels and negative ¹³I WBS, or patients whose Tg level was low, but showed abnormal findings in various imaging methods.

The age of patients at the time of ^{18}FDG PET/CT scans ranged from 11 to 79 years (mean age 46.37 \pm 15.69 years). Ninety-four patients (90.4%) were diagnosed with papillary thyroid carcinoma (PTC) and 10 patients (9.6%) were diagnosed with follicular thyroid carcinoma compatible with pathology findings. The disease stage at diagnosis was defined according to the TNM Classification System of Malignant Tumours. The pathologic tumour stages are listed in Table 1.

Radioactive ^{13}I therapy was applied to all patients at least once before ^{18}FDG PET/CT imaging was performed. The number of therapy regimens of patients ranged from 1 to 7 times, with the mean being 2.55 \pm 1.31 and the median being 2. The average dose of ^{131}I

Table 1: Distribution of stages.

		N	%
01	Stage 1	66	63.5
	Stage 2	1	1.0
Stage	Stage 3	24	23.1
	Stage 4	13	12.5
	T1a	9	8.7
	T1b	10	9.6
T Stage	T2	6	5.8
. Clago	Т3	56	53.8
	T4	23	22.1
	N0	79	76.0
N Stage	N1a	7	6.7
	N1b	18	17.3
М	M0	104	100



was 351.59 \pm 243.32 and the median was 300 mCi (11.100 MBq). Laboratory results (TSH, Tg, anti-Tg) at the time of 18 FDG PET/CT scans are shown in Table 2. Serum TSH, Tg, and anti-Tg values were measured by radioimmunoassay or enzyme-linked immunosorbent assay in all cases. The tests were repeated in a different centre to increase accuracy.

Tg levels ranged 0.1–1000 ng/ml, the average being 14.40 \pm 4.71. The distribution of Tg serum levels were as follows: 17.3% (n = 18) <5 ng/ml; 18.3% between 5 and 9.9 ng/ml; 28.8% (n = 30) between 10 and 19.9 ng/mL and 35.6% ≥20 ng/ml. Anti-Tg measurement ranged 0–120 (average = 18.87 \pm 9.55). TSH levels were between 0 and 100 (ng/ml) (average = 63.86 \pm 38.98; median = 74.7). Forty patients (39%) underwent operation following ¹⁸FDG PET/CT imaging, 45 patients (43%) were included in the clinical-radiological follow-up, and 19 patients (18%) were treated with RAI.

¹⁸FDG PET/CT images were acquired with a 6-slice multidetector CT integrated high-resolution PET scanner (Biograph LSO HI-REZ PET/CT; Siemens, Chicago, Illinois, USA). ¹⁸F-FDG (444-629 MBq; 12–17 mCi) was intravenously injected into patients fasting a minimum of 4 hours with blood glucose levels <150 mg/dL. Following injection of ¹⁸FDG, patients rested for 60–90 minutes in a quiet room. Next, they emptied their bladders and were taken onto PET/CT scanner beds to assess the bio distribution of the radiopharmaceutical.

Tomogram images, non-contrast low-dose CT images from the vertex to the upper third portion of the thigh, as well as PET images, were acquired. PET data were acquired from 7-9 bed positions, for 3 minutes per bed position. PET images were reconstructed by iterative methods and attenuation correction was performed using a computed tomography attenuation correction series generated by CT images. Sagittal, coronal, and transverse images of PET were obtained. PET images, CT images, and retrospectively fused PET/CT images were simultaneously analysed. The main criterion for review was to identify increased focal ¹⁸FDG uptake above the background by visual assessment. Each focal ¹⁸FDG uptake on PET images was further analysed on corresponding CT images. Focal 18FDG uptake (e.g., the salivary gland, muscle, adipose tissue, and normal lymphoid tissue) on CT scans was considered to be a physiological manifestation. The presence of abnormal, focal ¹⁸FDG uptake in the lymph nodes or soft tissue mass on corresponding CT images was considered significant in terms of recurrence or metastasis. Mild ¹⁸FDG uptake in inflammatory/infectious lesions on corresponding CT was not regarded as recurrence/metastasis.

Findings obtained from ¹⁸FDG PET/CT scan imaging were correlated with histological examination, other imaging modalities such as USG, CT, and MRI; post-therapeutic ¹³¹I WBS, subsequent Tg titres, and clinical follow-up. ¹⁸FDG PET/CT scan findings were classified as follows:

(1) true negative (TN), significant ¹⁸FDG accumulation on ¹⁸FDG PET/CT in assessing for recurrence or metastasis not noted, no foci noted by various diagnostic methods, and improved or stable Tg titre without the need for further treatment; (2) true-positive (TP), histopathology findings of 18FDG accumulation confirmed to be positive by re-operation or by biopsy, enhanced Tg level detected in aspiration fluid and confirmed by other imaging techniques, or persistently abnormal follow-up Tg titre and increased Tg titre that

does not decrease after empirical high-dose radioiodine treatment; (3) FN, negative PET/CT findings in terms of recurrence or metastatic disease, but histopathologically established carcinoma, or any pathological focus determined by other methods; and (4) false positive (FP): any carcinoma not detected by means of histological examination of a lesion that has been evaluated as recurrence or metastasis by ¹⁸FDG PET/CT, or ¹⁸FDG accumulation is not confirmed by another method.

For statistical analyses, Number Cruncher Statistical System (NCSS) 2007 & Power Analysis and Sample Size (PASS) 2008 Statistical Software (Utah, USA) was used. Student's t test was used for the comparison of descriptive statistical methods (mean, standard deviation, median, rate, and frequency) and normally distributed parameters; Mann-Whitney U test was used for the comparisons of non-normally distributed parameters. Fisher's exact test and Yates Continuity Correction (Yates-corrected chi-squared) test were used for qualitative comparison. The diagnostic screening tests (sensitivity, specificity, PPV, NPV, and the ROC curve analysis were used for determining the cut-off value for parameters. P < 0.05 was considered significant.

Results

Using ¹⁸FDG PET/CT, 54 out of a total of 104 patients, were identified to have abnormal metabolic activity consistent with metastatic and/or local disease. Thirty-nine of these patients underwent surgery (Figures 1, 2), of which, 6 were followed-up clinically/radiologically and 9 received RAI therapy (Figure 3). Empirical RAI therapy was given to 10 patients despite having no lesions accumulating ¹⁸FDG. Only one patient without any lesions accumulating ¹⁸FDG, as determined by ¹⁸FDG PET/CT, was operated upon. This was due to an abnormal soft tissue lesion on the right side of the thyroid gland through the neck USG, but the histopathology findings were benign. Overall, 45.2% of patients (n = 47) were determined to have TP findings, 6.7% (n = 7) had FP findings, 46.2% (n = 48) had TN findings, and 1.9% (n = 2) had FN findings. Cases of recurrence/metastasis on PET/CT are summarized in Table 3.

The mean serum Tg levels of patients showing recurrence/metastasis on PET/CT was 23.03 ± 4.27 while that of cases without recurrence/metastasis was 8.67 ± 4.50 (Table 4). Accordingly, there was a statistically significant difference with regard to serum Tg levels based on recurrence/metastasis on PET/CT (p < 0.01). The serum Tg levels were found to be significantly higher in cases with recurrence/

Table 2: Distributions of thyroglobulin, anti-thyroglobulin, and TSH.

	Min-Max (ng/ml)	Mean ± SD
Thyroglobulin	0.1–1000	14.40 ± 4.71
Anti-thyroglobulin	0–120	9.55 ± 18.87
TSH	0–100	63.86 ± 38.98

Table 3: Recurrence/metastasis on PET.

	Recurrence/metastasis on PET		
	No (n = 50)	Present (n = 54)	
	n (%)	n (%)	
True positive	0 (0%)	47 (87.0%)	
False positive	0 (0%)	7 (13.0%)	
True negative	48 (96.0%)	0 (0%)	
False negative	2 (4.0%)	0 (0%)	

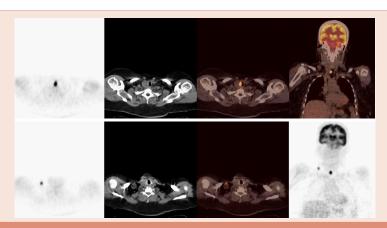

Figure 1: A 32-year-old woman underwent thyroidectomy in 2007 due to papillary carcinoma (classical variant). ¹⁸FDG PET/CT revealed an intense hypermetabolic lesion consistent with recurrence located inferior to the right thyroid lobe and a hypermetabolic mass/lesion. This suggests metastatic lymphadenopathy located in the right supraclavicular area of the patient who had TSH 100 mui/L, Tg 47.9 ng/ml, and had undergone a total of 350 mCi ¹³¹ ablation therapy twice. Following ¹⁸FDG PET/CT, the result of histopathologic examinations after excisions of right thyroid lobe and the right supraclavicular lymph node confirmed papillary carcinoma metastasis.

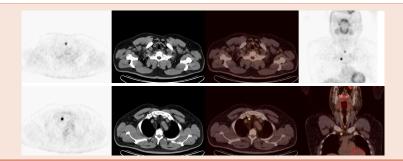

Figure 2: A 49-year-old woman underwent thyroidectomy due to papillary carcinoma (classical variant) in 2009. ¹⁸FDG PET/CT imaging revealed a hypermetabolic nodular lesion representing a residual or recurrent tumour, located anterior to the trachea at the level of the superior part of the jugulum. There was another hypermetabolic lesion regarded as the right prevascular group of lymph nodes in the patient, who had TSH levels of 35 mUl/L, Tg levels of 4.8 ng/ml, and had undergone a total of 250 mCi ¹³I ablation therapy twice. After ¹⁸FDG PET/CT, the result of pathology reports confirmed papillary carcinoma metastasis following excisions anterior to the trachea and of the right supraclavicular lymph node.

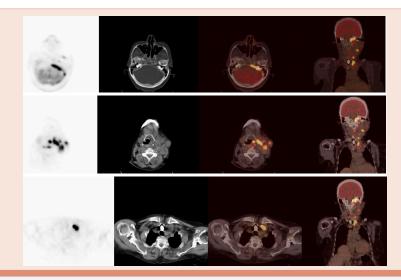

Figure 3: A 76-year-old man underwent thyroidectomy in 2011 due to widely invasive follicular carcinoma. Afterwards, ¹⁸FDG PET/CT imaging showed multiple metastatic hypermetabolic lesions in the occipital bone, tracheostomy area, left side of the neck, and mediastinum. The patient had TSH levels of 44.8 mui/L, Tg > 1000 ng/mL, and was undergoing 250 mCi ¹³¹I ablation therapy.



metastasis on PET as compared to cases without recurrence/metastasis (Table 4).

Calculation of cut-off values of Tg was considered, and ROC analysis and diagnostic screening tests were used according to recurrence/metastasis on PET for determining the cut-off value. The best cut-off value was determined to be 10.4 for Tg serum levels, and the area under ROC curve was 62.7% with a standard deviation 5.4% (Tables 5, 6).

For the 104 patients included in this study, the sensitivity, specificity, PPV, NPV, and the accuracy of PET/CT examinations were found to be 95.92%, 87.27%, 87.04%, 96.00%, and 91.35%, respectively. In patients with Tg levels <10.4; the sensitivity, specificity, PPV, NPV, and the accuracy of PET/CT were established to be 94.12%, 91.30%, 88.89% 95.45% and 92.50%, respectively. In patients with Tg levels \geq 10.4; the sensitivity, specificity, PPV, NPV, and the accuracy of PET/CT were detected to be 96.88%, 84.38%, 86.11%, 96.43%, and 90.63%, respectively. The statistical analyses of our patients are summarized in Table 7.

Discussion

In 104 DTC cases with a negative ¹³¹I WBS despite elevated serum Tg levels, or those with abnormal lesions identified by other imaging modalities, we found that the overall sensitivity and specificity of

Table 4: The association between recurrence/metastasis on PET and the level of thyroglobulin.

or aryrogrobann.				
	Recurrence/Meta			
	Absent (n = 50)	Present (n = 54)	Р	
	Mean ± SD	Mean ± SD		
Thyroglobulin	8.67 ± 4.50 (ng/ml)	23.03 ± 4.27	a0.001**	
^a Student t test	**p < 0.01			

Table 5: Area under the ROC curve.

Area under the ROC curve				
Thyroglobulin				
Area	Standard Deviation	Р	95% Confidence interval	
	Standard Deviation	P	Above	Below
0.627	0.054	0.026*	0.520	0.733

Table 6: The evaluation of PET/CT findings.

	All patients (n = 104)	Tg < 10.4 (n = 40)	Tg ≥ 10.4 (n = 64)
Positive	54	18	36
Negative	50	22	28
True positive	47	16	31
True negative	48	21	27
False positive	7	2	5
False negative	2	1	1

Table 7: The association of PET/CT results with the cut-off value.

	All patients (n = 104)	Tg < 10.4 (n = 40)	Tg ≥ 10.4 (n = 64)
Sensitivity	95.92	94.12	96.88
Specificity	87.27	91.30	84.38
PPV	87.04	88.89	86.11
NPV	96.00	95.45	96.43
Accuracy	91.35	92.50	90.63

¹⁸FDG PET/CT in the detection and localization of recurrence, or in establishing the diagnosis of metastatic thyroid cancer, were 95.92% and 87.27%, respectively. In addition, our PPV, NPV, and accuracy were 87.04%, 96.00%, and 91.35%, respectively. In a study by Na et al., performed on patients diagnosed with DTC with elevated serum Tg levels despite negative ¹³¹I WBS, the overall sensitivity, specificity, accuracy, PPV, and NPV of ¹⁸FDG PET/CT were 69.4%, 66.7%, 69.1%, 95.6%, and 17.4%, respectively [15]. The sensitivity of ¹⁸FDG PET/CT was 68.4% in another study performed on 61 patients with suspected recurrence [16]. In a multicentre study conducted in a cohort of 220 German patients, the sensitivity of ¹⁸FDG PET/CT was 75%. However, the sensitivity increased to 85% when only those with negative ¹³¹I WBS were taken into account. In that study, ¹⁸FDG PET/ CT was reported to be superior to other imaging methods in a group of patients with negative diagnostic ¹³¹I WBS, but with positive serum Tg levels [17].

Our findings have also suggested that ¹⁸FDG PET/CT is a potentially helpful method in detecting loco-regional recurrence or distant metastasis as well as precise localization in patients with DTC. We obtained TP results in 87.0% (n = 47/54) of patients with lesions accumulating ¹⁸FDG, suggesting recurrence/metastasis on PET/ CT scans. The lungs and bone marrow are the most common locoregional metastases of thyroid cancer [18]. Similarly, in 10 patients, we observed loco-regional and pulmonary metastases to be the first and second most frequent site of metastasis, respectively. The rate of TN results of our study was 96.0%. These findings were confirmed by neck USG, CT/MRI, and clinical follow-up. In a study by Jeong et al., regarding staging of cervical lymph nodes in patients with PTC, ¹⁸FDG PET/CT neck USG and contrast-enhanced neck CT were performed and the authors reported no significant difference with regard to lymph node imaging [19]. However, it must be kept in mind that reactive changes in the neck region after thyroidectomy and radioiodine treatment is likely to result in misinterpretation of radiological data. Therefore, ¹⁸FDG PET/CT should be the method of choice during follow-up [19].

We identified false positive results in 7 patients (13.0%). Since 3 out of 7 patients had foci suggesting recurrence in the thyroid region of the neck on the ¹⁸FDG PET/CT, 2 were identified to have granulomatous inflammation based on the pathological result of excision, and 1 had dyskaryotic cells according to biopsy findings; ¹⁸FDG PET/CT results were considered to be FP. The images of lymph nodes in the neck of another 4 cases were evaluated as DTC metastasis on the ¹⁸FDG PET/CT. However, the result of a neck dissection performed in 2 of the cases proved to be reactive hyperplasia, and histology findings of a lymph node biopsy of the other 2 cases proved to be mature and immature lymphoid cells. The literature describes reasons that may yield FP findings, including a secondary malignancy, parathyroid adenoma, focal abscesses, and thyroiditis [16]. A variety of studies reported that visualizing physiologic uptake of FDG in non-specific brown fat, muscle, vocal cord, salivary glands, tonsils, and other lymphoid tissues using ¹⁸FDG PET in lieu of ¹⁸FDG PET/CT, yields FN findings [20,21]. Instead of ¹⁸FDG PET, we used ¹⁸FDG PET/CT, which provides both anatomical and metabolic information, and was able to differentiate the physiological ¹⁸FDG uptake from pathological ¹⁸FDG uptake.

Another recent study reported an increase in specificity from



50% to 89% when comparing ¹⁸FDG PET results with those of ¹⁸FDG PET/CT, respectively [16]. Two out of our 50 cases (4.0%) without any lesions on ¹⁸FDG PET/CT, showed FP findings. One of these patients RAI-WBS with a 5-mCi dose of 131I had been negative, showed pathological uptake in the thyroid region on ¹³¹I WBS, after empiric high dose ¹³¹I was administered following ¹⁸FDG PET/CT. As seen with this patient, high-dose RAI therapy should be empirically administered to patients in whom no foci is detected with advanced imaging techniques; it is likely to assess whether pathologic RAI uptake exists or not on screening following therapeutic dose. This is important for determining further treatment options. The other FP case had a lesion suggestive of recurrence in the thyroid region, which was detected on MRI performed after ¹⁸FDG PET/CT, with a significant elevation in Tg levels (from 17.4 ng/ml to 71.3 ng/ml) during follow-up. An increase in Tg levels indicated the presence of active disease; therefore, it was evaluated to be FN.

 $^{131}\mathrm{I}$ negative cases as well as anti-Tg antibody positivity is one of the important dilemmas in the follow-up of DTC. As antibodies cause alterations in Tg measurements, calculating Tg levels does not have any contribution to follow-up in these cases. $^{131}\mathrm{I}$ WBS has been used in residual tumour research, and in the presence of antibody positivity, it is assumed to indicate a residual tumour. $^{131}\mathrm{I}$ WBS performed with low-dose especially for diagnosis has relatively low sensitivity therefore, $^{18}\mathrm{FDG}$ PET is considered invaluable for routine follow-up algorithms. The mean of anti-Tg levels of our patients was 18.87 ± 9.55 and we found no suspected increase in any patient.

In our study, the average serum Tg level was 23.03 ± 4.27 ng/ ml, in cases showing recurrence/metastasis on ¹⁸FDG PET/CT, while it was 8.67 ± 4.50 ng/ml in those without recurrence/metastasis on ¹⁸FDG PET/CT. There was a statistically significant difference between Tg measurements based on recurrence/metastasis (p < 0.01), i.e., the rate of Tg measurements in cases with recurrence/ metastasis was higher than those without recurrence/metastasis. Choi et al., found a considerably higher difference between sensitivity of ¹⁸FDG PET and serum Tg levels (p < 0.0005) [22]. We calculated the Tg cut-off value and considered the best Tg cut-off value to be 10.4 based on recurrence/metastasis on ¹⁸FDG PET/CT exams. Schluter et al., reported that rising Tg levels were positively correlated with TP ¹⁸FDG PET findings, and proposed that ¹⁸FDG PET is beneficial when the level of Tg is >10 ng/ml [23]. Although most studies have emphasized that ¹⁸FDG PET/CT identifies the foci of recurrence/ metastasis with great accuracy when the Tg value is ≥10 ng/ml [23-25], a limited number of studies have reported that no association exists between ¹⁸FDG PET/CT findings and Tg titres [26].

We found that a large number of $^{18}\mathrm{FDG}$ PET/CT findings were TP in DTC patients with Tg levels ≥ 10.4 ng/mL. When Tg levels surpass the threshold i.e., ≥ 10.4 ng/mL, $^{18}\mathrm{FDG}$ PET/CT has a high impact in locating the foci of diseases in accordance with the literature. In a study by Ma et al., a threshold value of 10 ng/ml was used for Tg measurements for administering $^{131}\mathrm{I}$, and this value has been proposed in the ATA manual [5,27]. At this point, however, it should be noted that clinicians may consider $^{18}\mathrm{FDG}$ PET/CT scans necessary in the presence of stable disease in order to rule out focal active disease and to decide follow-up. We reported the number of TP $^{18}\mathrm{FDG}$ PET/CT findings to be 21 out of 40 DTC patients with Tg levels <10.4 ng/ml and we calculated NPV to be 95.45%; therefore, this suggests that use of $^{18}\mathrm{FDG}$ PET/CT is appropriate for the aforementioned reasons.

It has been reported that NPV of the ¹⁸FDG PET/CT examination is 93% in the presence of lower serum Tg levels [8]. We classified patients as having TN findings if they exhibited a long disease-free period during follow-up. Previous studies, as well as ours, should be interpreted carefully because DTC progression is slow. In the current study, the number of DTC patients with FP findings (n = 7) is consistent with the literature [16]. Of these 7 cases, 5 had serum Tg levels \geq 10.4 ng/ml. This explains why specificity, PPV, and accuracy in this group are lower in patients with serum Tg levels <10.4 ng/ml. The reason why specificity of ¹⁸FDG PET/CT in cases with Tg levels \geq 10.4 ng/ml was relatively lower than those with levels <10.4 ng/ml was attributed to 5 of the 7 patients with false-positive findings, having Tg levels \geq 10.4 ng/ml.

One of the potential indications for ¹⁸FDG PET/CT that is significant, but does not draw enough attention, is the evaluation of lesions suspected of metastasis via imaging methods. Ultrasonography is a conventional imaging modality that provides the most significant contribution to the follow-up of DTC, and is a rapid and valuable test method in the evaluation of local recurrence and regional lymph node metastasis. 131 I WBS together with 18FDG PET/CT is beneficial for the follow-up evaluation of lesions detected by imaging methods, but not suitable for needle biopsy. Although serum Tg level was <2 ng/ml in our 12 patients, USG findings proved to be suspicious. Hence, 18FDG PET/CT examination was performed and revealed that 6 patients had abnormal lesions accumulating ¹⁸FDG. Of these lesions, 3 raised doubts about metastasis in cervical lymph nodes. The other 3 lesions were suspected of recurrence in the thyroid region, and metastases in the proximal left clavicle and in the lungs. Chest CT scans confirmed suspicious metastatic lesions found in the lungs, and the other 5 cases underwent operation. Histopathological findings confirmed bone metastasis of the follicular carcinoma in the left clavicle and the others were metastases from PTC. The findings of 18FDG PET/CT on these 6 patients were accepted as TP. In the other 6 cases with serum Tg level <2 ng/ml, no lesion accumulating FDG was detected on ¹⁸FDG PET/CT and TN findings were confirmed during clinical follow-up.

Given the findings of our study, we showed that ¹⁸FDG PET/CT is useful in detecting both recurrence/metastasis and revealing TP findings. Therefore, it is safe and valuable to follow-up patients with suspicion of recurrence by radiological/clinical findings, despite lower serum Tg levels. Altenvoer et al., reported that ¹⁸FDG PET/CT is a potentially useful method to detect metastatic lesions/recurrence, when a serum Tg cut-off level is around 20 ng/mL [28]. Bertagna et al., demonstrated that for patients with Tg levels >21 ng/mL, ¹⁸FDG PET/CT has the highest accuracy [29]. Dahel et al., studied 16 patients with DTC, and reported that it is also possible to detect recurrence by means of ¹⁸FDG PET/CT imaging in patients with Tg levels <10 ng/mL [30]. Kim et al., suggested that independent of serum Tg levels, ¹⁸FDG PET/CT has good sensitivity and specificity in the detection of recurrent PTC in 61 patients [31].

In 2011, Bannas et al., analysed ¹⁸FDG PET/CT findings of 30 DTC patients who had high serum Tg levels and negative radioiodine WBS, after a total thyroidectomy followed by radioiodine ablation. FDG accumulating lesions were identified by ¹⁸FDG PET/CT in 19/30 patients. ¹⁸FDG PET/CT results were TP, FP, TN, and FN in 17, 2, 3, and 8 patients, respectively. Overall sensitivity, specificity, and accuracy were 68.0%, 60.0%, and 66.7%, respectively. The sensitivity,



specificity, and accuracy were considerably elevated in the subgroups by 70.0%, 100.0%, and 71.4%, respectively [32]. Na et al., examined ^{18}FDG PET/CT images of 60 DTC patients with elevated serum Tg levels as well as negative radioiodine WBS in 2010. They divided the patients into 4 sub-groups (2 ng/ml \leq stimulated Tg [sTg] < 5 ng/ml; 5 ng/ml \leq sTg < 10 ng/ml; 10 ng/ml \leq sTg < 20 ng/ml; and \geq 20 ng/ml) and found that the sensitivity of PET/CT according to Tg levels was 28.6% when Tg was between 2 and 5, 57.1% between 5 and 10, 60.0% between 10 and 20, and 85.7% when Tg was \geq 20 ng/ml [15]. In a study by Shammas et al., comprising of 61 DTC patients, the overall sensitivity, specificity, and accuracy of ^{18}FDG PET/CT were 68.4%, 82.4%, and 73.8%, respectively. The sensitivity of the F- ^{18}FDG PET/CT was observed to be 60%, 63%, and 72% in the groups with serum Tg levels <5, 5 to 10, and >10 ng/ml, respectively [16].

Conclusion

A precise Tg cut-off value of ¹⁸FDG PET/CT is yet to be identified. Since ¹⁸FDG PET/CT enables identification of residual disease and metastatic foci in cases that lack capability of ¹³¹I accumulation, it should be included in routine follow-up algorithms for DTC. While metastatic foci accumulating ¹³¹I respond well to treatment with high doses of ¹³¹I, foci not accumulating ¹³¹I will have to be evaluated primarily for surgery. Therefore, determination of the ¹³¹I negative foci may be of critical importance for both the treatment approach and ultimately for survival. In patients with DTC, ¹⁸FDG PET/CT is a valuable imaging method in the evaluation of cases with abnormally high serum Tg levels, in patients with abnormal lesions identified with other imaging modalities, in eliminating the presence of active foci, and in optimizing appropriate decision-making during follow-up.

References

- Wells SA (2008) Cancer of the endocrine system. In: Devita VT, Hellman S, Rosenberg SA, editors. Cancer: Principles and practice of oncology. 8th Ed. Philadelphia: Lippincott Williams & Wilkins 44: 1655–1682.
- Kloos RT, Mazzaferri EL (2005) A single recombinant human thyrotropinstimulated serum thyroglobulim measurement predicts differentiated thyroid carcinoma metastases three to five years later. J Clin Endocrinol Metab 90: 5047–5057.
- Haugen BR, Lin EC (2001) Isotope imaging for metastatic thyroid cancer. Endocrinol Metab Clin North Am 30: 469–492.
- Ma C, Kuang A, Xie J, Ma T (2005) Possible explanations for patients with discordant findings of serum thyroglobulin and I-131 whole-body scanning. J Nucl Med 46: 1473–1480.
- Cooper DS, Doherty GM, Haugen BR, Kloos RT, Lee SL, et al. (2009) Revised American Thyroid Association management guidelines for patients with thyroid nodules and differentiated thyroid cancer. Thyroid 19: 1167– 1214
- Feine U, Lietzenmayer R, Hanke JP, Held J, Wöhrle H, et al. (1996) Fluorine-18-FDG and Iodine-131 iodide uptake in thyroid cancer. J Nucl Med 37: 1468–1472.
- Wartosfky L, Sherman SI, Gopal J, Schlumberger M, Hay ID (1998) The use of radioactive iodine in patients with papillary and follicular thyroid cancer. J Clin Endocrinol Metab 83: 4195-4203.
- Alnafisi NS, Driedger AA, Coates G, Moote DJ, Raphael SJ (2000) FDG PET of recurrent or metastatic I131-negative papillary thyroid carcinoma. J Nucl Med 41: 1010–1015.
- 9. Shiga T, Tsukamoto E, Nakada K, Morita K, Kato T, et al. (2001)Comparison

- of F18-FDG, 131I-Na and 201-TI in diagnosis of recurrent or metastatic thyroid cancer. J Nucl Med 42: 414-419.
- Feine U (1998) Fluor-18-deoxyglucose positron emission tomography in differentiated thyroid cancer. Eur J Endocrinol 138: 492–496.
- Joensuu H, Ahonen A (2008) Imaging of metastases of thyroid carcinoma with fluorine-18-fluorodeoxyglucose. J Nucl Med 28: 910–914.
- Hung GU, Lee KW, Liao PY, Yang LH, Yang KT (2008) The insuence of I-131 theraphy on FDG uptake in differentiated thyroid cancer. Ann Nucl Med 22: 481–485.
- Hussain HK, Britton KE, Grossman AB, Reznek RH (2004) Thyroid cancer.
 In: Husband JE, Reznek RH, editors. Imaging in oncology. 2nd Ed. London, UK: Taylor and Francis 669–709.
- 14. Leboulleux S, Schroeder PR, Busaidy NL, Auperin A, Corone C, et al. (2009) Assessment of the incremental value of recombinant thyrotropin stimulation before 2-[18F]-fluoro-2-deoxy-D-glucose positron emission tomography/ computed tomography imaging to localize residual differentiated thyroid cancer. J Clin Endocrinol Metab 94: 1310–1316.
- 15. Na SJ, Yoo IeR, O JH, Lin C, Lin Q, et al. (2012) Diagnostic accuracy of (18) F-fluorodeoxyglucose positron emission tomography/computed tomography in differentiated thyroid cancer patients with elevated thyroglobulin and negative (131)I whole body scan: evaluation by thyroglobulin level. Ann Nucl Med 26: 26–34.
- Shammas A, Degirmenci B, Mountz JM, McCook BM, Branstetter B, et al. (2007) 18F-FDG PET/CT in patients with suspected recurrent or metastatic well-differentiated thyroid cancer. J Nucl Med 48: 221–226.
- Grünwald F, Kälicke T, Feine U, Lietzenmayer R, Scheidhauer K, et al. (1999) Flourine-18 flourodeoxyglucose positron emission tomography in thyroid cancer: results of a multicentre study. Eur J Nucl Med 26: 1547–1552.
- Lin JD, Huang MJ, Juang JH, Chao TC, Huang BY, et al. (1999) Factors related to the survival of papillary and follicular thyroid carcinoma patients with distant metastases. Thyroid 9: 1227–1235.
- Jeong HS, Baek CH, Son YI, Choi JY, Kim HJ, et al. (2006) Integrated F18-FDG PET/CT for the initial evaluation of cervical node level of patients with papillary thyroid carcinoma: comparison with ultrasound and contrastenhanced CT. Clin Endocrinol 65: 402–407.
- Cook GJ, Maisey MN, Fogelman I (1999) Normal variants, artefacts and interpretative pitfalls in PET imaging with 18-fluoro-2-deoxyglucose and carbon-11 methionine. Eur J Nucl Med 26: 1363–1378.
- Von Schulthess GK, Hany TF (2008) imaging and PET-PET/CT imaging. J Radiol 89: 438–447.
- 22. Choi MY, Chung JK, Lee HY, So Y, Park do J, et al. (2006) The clinical impact of 18F-FDG PET in papillary thyroid carcinoma with a negative 131I whole body scan: a single-center study of 108 patients. Ann Nucl Med 20: 547–552.
- 23. Schluter B, Bohuslavizki KH, Beyer W, Plotkin M, Buchert R, et al. (2001) Impact of FDG PET on patients with differentiated thyroid cancer who present with elevated thyroglobulin and negative 131I scan. J Nucl Med 42: 71–76.
- 24. Bertagna F, Biasiotto G, Orlando E, Bosio G, Giubbini R (2010) Role of 18F-fluorodeoxyglucose positron emission tomography/computed tomography in patients affected by differentiated thyroid carcinoma, high thyroglobulin level, and negative 131l scan: review of the literature. Jpn J Radiol 28: 629–636.
- Mirallié E, Guillan T, Bridji B, Resche I, Rousseau C, et al. (2007) Therapeutic impact of 18FDG-PET/CT in the management of iodine-negative recurrence of differentiated thyroid carcinoma. Surgery 142: 952–958.
- 26. Vera P, Kuhn-Lansoy C, Edet-Sanson A, Hapdey S, Modzelewski R, et al. (2010) Does recombinant human thyrotropin-stimulated positron emission tomography with [18F]fluoro-2-deoxy-D-glucose improve detection of recurrence of well-differentiated thyroid carcinoma in patients with low serum thyroglobulin? Thyroid 20: 15–23.
- 27. Ma C, Xie J, Kuang A (2005) Is empiric I-131 therapy justified for patients



- with positive thyroglobulin and negative I-131 whole-body scanning results? J Nucl Med 46: 1164-1170.
- 28. Altenvoerde G, Lerch H, Kuwert T, Matheja P, Schafers M, et al. (1998) Positron emission tomography with F-18-deoxyglucose in patients with differentiated thyroid carcinoma, elevated thyroglobulin levels, and negative iodine scans. Langenbecks Arch Surg 383: 160–163.
- Bertagna F, Bosio G, Biasiotto G, Rodella C, Puta E, et al. (2009) F-18 FDG-PET/CT evaluation of patients with differentiated thyroid cancer with negative I-131 total body scan and high thyroglobulin level. Clin Nucl Med 34: 756–761.
- 30. Dahele M, Ung YC, Ehrlich L, Silverberg J, Balogh J, et al. (2008)
- 18F-fluorodeoxyglucose positron emission tomography-computed tomography for suspected recurrent papillary thyroid cancer: early experience at Sunnybrook Health Sciences Centre. J Otolaryngol Head Neck Surg 37: 712–717.
- 31. Kim KH, Shong MH, Seo YD, Kim SM (2009) Usefulness of 18F-FDG PET/ CT in locoregional recurrence of differentiated thyroid cancer: comparison PET/CT to PET and neck ultrasonography for biopsy-proven lesions. Nucl Med Mol Imaging 43: 411–420.
- 32. Bannas P, Derlin T, Groth M, Apostolova I, Adam G, et al. (2012) Can (18) F-FDG-PET/CT be generally recommended in patients with differentiated thyroid carcinoma and elevated thyroglobulin levels but negative I-131 whole body scan? Ann Nucl Med 26: 77–85.

Copyright: © 2015 Doner RK, et al. This is an open-access article distributed under the terms of the Creative Commons Attribution License, which permits unrestricted use, distribution, and reproduction in any medium, provided the original author and source are credited.