







ISSN: 2455-8702

DOI: https://dx.doi.org/10.17352/ijcm

## **Clinical Image**

## **Exclusive Image Gallery on Human Spinal Cord Regeneration**

## **Giselher Schalow\***

MD, PhD, Untere Kirchmatte 6, CH-6207 Nottwil, Switzerland

Received: 22 May, 2019 Accepted: 15 June, 2019 Published: 16 June, 2019

\*Corresponding author: Giselher Schalow, Professor, Untere Kirchmatte 6, CH-6207 Nottwil, Switzerland, E-mail: g\_schalow@hotmail.com

https://www.peertechz.com

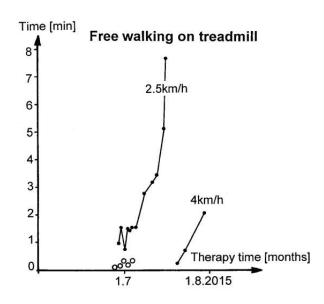



Figure 49: Improvement of free walking on treadmill of the 10-year-old patient Nefeli with a SCI. At the beginning a walking speed of 2.5km/h was only possible, later on a speed of 4km/h became possible. The patient walked without shoes to have a better sensory input and in this way a higher stability, which was the limiting factor of continuous walking.

Copyright: © 2019 Schalow G. This is an open-access article distributed under the terms of the Creative Commons Attribution License, which permits unrestricted use, distribution, and reproduction in any medium, provided the original author and source are credited.