







ISSN: 2455-8702

DOI: https://dx.doi.org/10.17352/ijcm

## **Clinical Image**

## **Exclusive Image Gallery on Human Spinal Cord Regeneration**

## **Giselher Schalow\***

MD, PhD, Untere Kirchmatte 6, CH-6207 Nottwil, Switzerland

Received: 22 May, 2019 Accepted: 15 June, 2019 Published: 16 June, 2019

\*Corresponding author: Giselher Schalow, Professor, Untere Kirchmatte 6, CH-6207 Nottwil, Switzerland, E-mail: g\_schalow@hotmail.com

https://www.peertechz.com

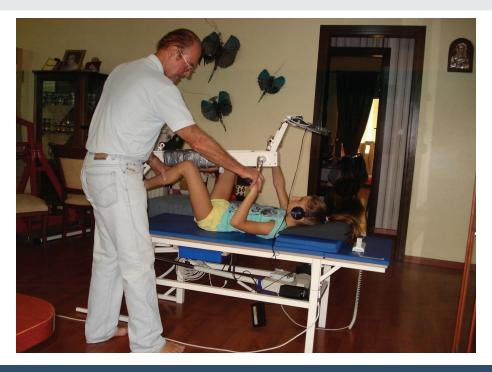

Figure 77: Exercising on the special CDT device with coordinated support by the Author. The Author recognized with the left hand when Nefeli started to sweat in the leg first time after the SCI, which means that the sympathetic nervous system re-innervated the body below the injury level Th10.

Copyright: © 2019 Schalow G. This is an open-access article distributed under the terms of the Creative Commons Attribution License, which permits unrestricted use, distribution, and reproduction in any medium, provided the original author and source are credited.

07