

Clinical Image

Exclusive Image Gallery on Human Spinal Cord Regeneration

Giselher Schalow*

MD, PhD, Untere Kirchmatte 6, CH-6207 Nottwil, Switzerland

Received: 22 May, 2019

Accepted: 15 June, 2019

Published: 16 June, 2019

*Corresponding author: Giselher Schalow, Professor, Untere Kirchmatte 6, CH-6207 Nottwil, Switzerland, E-mail: g_schalow@hotmail.com

<https://www.peertechz.com>

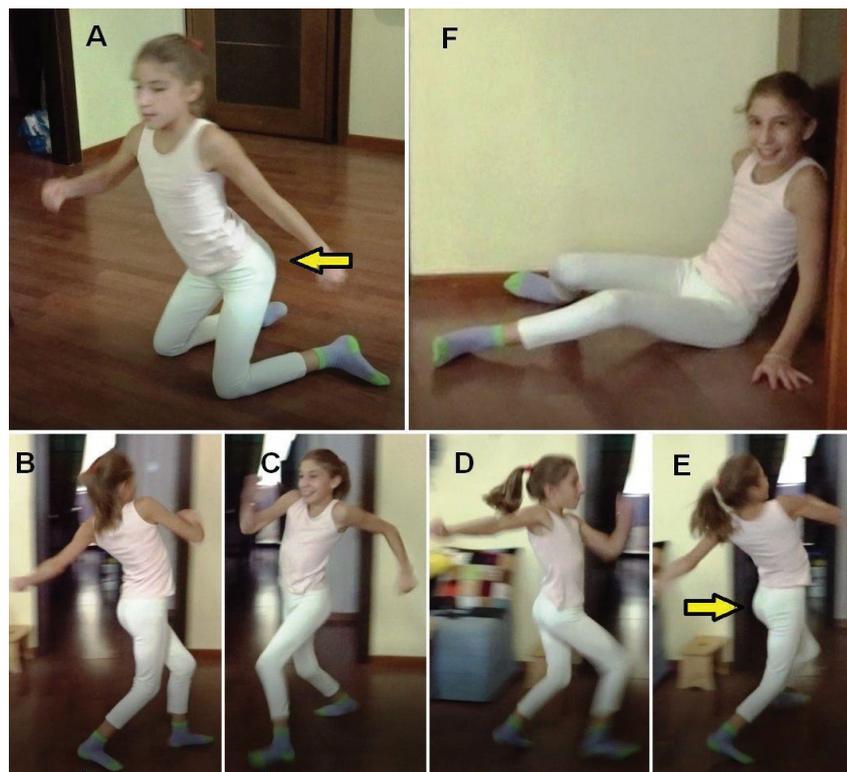

Figure 80: Running to improve pelvis positioning in a patient with a SCI at the level of Th10/11. A. During walking on knees, the pelvis is too much backwards mainly because of spasticity. B-E. During running the patient is able to bring the pelvis forward, especially in E. F. After running 10 times the distance of 6m the patient was exhausted but happy. Note that the patient is strongly using her arms to increase the running speed. A high-speed camera would have been needed to improve the quality of the pictures.

Copyright: © 2019 Schalow G. This is an open-access article distributed under the terms of the Creative Commons Attribution License, which permits unrestricted use, distribution, and reproduction in any medium, provided the original author and source are credited.