Peertechz



Radiology and Radiation Oncology

Short communication

Medulloblastoma

Indu Rekha Meesa*

Synergy Radiology, LLC, 5001 US Highway 30 W. Ste D, Fort Wayne, IN 46818, USA

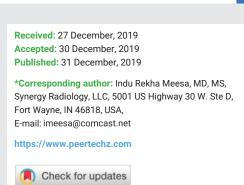

Introduction

Pediatric brain tumors are the most common solid tumors that develop in children second only to leukemia. They also account for the most cancer deaths in this patient population [1]. 7% of all the brain tumors that were diagnosed between 2006 and 2010 in the United States were in patients younger than 20 years of age [2]. Infratentorial tumors account for 45%-60% of brain tumors in children [3]. Some of the most common pediatric posterior fossa tumors are medulloblastoma, ependymoma, pilocytic astrocytoma, and atypical teratoid rhabdoid tumors. Medulloblastoma will be discussed in this paper.

Medulloblastoma

Medulloblastoma is the most common malignant brain tumor in childhood accounting for 40% of all posterior fossa tumors [4]. They are the most common tumor in the 6 to 11 year age group and comprise about 25% of brain tumors affecting children in that age range. They are highly malignant tumors composed of primitive, undifferentiated small, round cells [5].

In general, they are midline tumors developing within the vermis and grow into the fourth ventricle. In adults and adolescents, the tumor can be located in the cerebellar hemispheres [6,7]. Common imaging features include a hyper dense mass on CT, low signal on T2 weighted MR images and enhancement following contrast administration [8]. Other features such as hemorrhage, necrosis, and cyst formation can be present but they are not distinguishing features from various subtypes or other tumors [9]. The entire craniospinal axis must also be screened to determine the extent of leptomeningeal involvement [10] (Figures 1–4).

It is important for the radiologist to be aware of some of the more common pediatric brain tumors and their imaging features in order to make an accurate diagnosis in a timely manner and recommend additional workup as needed.

Acknowledgments

Priyanka Meesa, Undergraduate student at Duke University Akash Meesa, Undergraduate student at Duke University

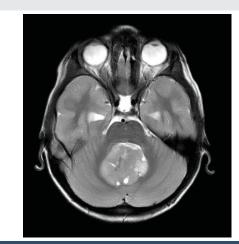

Figure 1: Axial T2 weighted MRI demonstrates a low signal predominantly solid mass in the midline, involving the fourth ventricle.

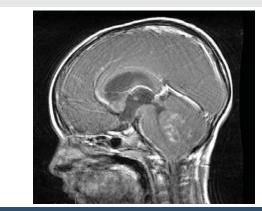

Figure 2: Sagittal T1 weighted post contrast MRI demonstrates an enhancing mass in the posterior fossa, likely arising from the vermis and extending into the fourth ventricle.

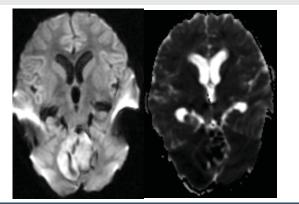

Figure 3: The mass demonstrates restricted diffusion on DWI sequences.

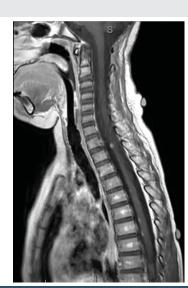

Figure 4: Sagittal T1 weighted post contrast MRI of the spine demonstrates leptomeningeal enhancement consistent with metastatic disease.

References

 Gurney J, Smith M, Bunin G (1999) CNS and miscellaneous intra- cranial and intraspinal neoplasms. In: Ries L, Smith M, Gurney J (eds) Cancer incidence and survival among children and adolescents: United States SEER program 1975–1995 NIH publication no. 99–4649. National Cancer Institute SEER Program, Bethesda 51–63.

0

- Ostrom QT, Gittleman H, Farah P, Ondracek A, Chen Y, et al. (2013) CBTRUS statistical report: primary brain and central nervous system tumors diagnosed in the United States in 2006-2010. Neuro-Oncol 15: ii1-ii56. Link: http://bit.ly/38KpWaD
- Pollack IF (1994) Brain tumors in children. N Engl J Med 331: 1500-1507. Link: http://bit.ly/2U18gec
- Davis FG, McCarthy BJ (2000) Epidemiology of brain tumors. Curr Opin Neurol 13: 635-640.
- Rickert CH, Paulus W (2001) Epidemiology of central nervous system tumors in children and adolescence based on the new WHO classification. Childs Nerv Syst 17: 503-511. Link: http://bit.ly/203v15S
- Maleci A, Cervoni L, Delfini R (1992) Medulloblastoma in children and in adults: a comparative study. Acta Neurochir 119: 62-67. Link: http://bit.ly/2t5z7Dx
- Koci TM, Chiang F, Mehringer CM, Yuh WT, Mayr NA, et al. (1993) Adult cerebellar medulloblastoma: imaging features with emphasis on MR findings. Am J Neuroradiol 14: 929-939. Link: http://bit.ly/2uC4MNa
- Brandão LA, Young Poussaint T (2017) Posterior fossa tumors. Neuroimaging Clin N Am 27: 1-37. Link: http://bit.ly/31bbxC1
- Perreault S, Ramaswamy V, Achrol AS, Chao K, Liu TT, et al. (2014) MRI surrogates for molecular subgroups of medulloblastoma. Am J Neuroradiol 35: 1263-1269. Link: http://bit.ly/2vwcucl
- Hayes LL, Jones RA, Palasis S, Aguilera D, Porter DA (2012) Drop metastases to the pediatric spine revealed with diffusion-weighted MR imaging. Pediatr Radiol 42: 1009-1013. Link: http://bit.ly/37BD01V

Discover a bigger Impact and Visibility of your article publication with Peertechz Publications

Highlights

- Signatory publisher of ORCID
- Signatory Publisher of DORA (San Francisco Declaration on Research Assessment)
- Articles archived in worlds' renowned service providers such as Portico, CNKI, AGRIS, TDNet, Base (Bielefeld University Library), CrossRef, Scilit, J-Gate etc.
- Journals indexed in ICMJE, SHERPA/ROMEO, Google Scholar etc.
- OAI-PMH (Open Archives Initiative Protocol for Metadata Harvesting)
- Dedicated Editorial Board for every journal
- Accurate and rapid peer-review process
- Increased citations of published articles through promotions
- Reduced timeline for article publication

Submit your articles and experience a new surge in publication services (https://www.peertechz.com/submission).

Peertechz journals wishes everlasting success in your every endeavours.

Copyright: © 2019 Meesa IR. This is an open-access article distributed under the terms of the Creative Commons Attribution License, which permits unrestricted use, distribution, and r eproduction in any medium, provided the original author and source are credited.