

**Received:** 20 January, 2025**Accepted:** 27 January, 2025**Published:** 28 January, 2025

***Corresponding author:** Zhang Yongkang, Master's Tutor, Department of Gastrointestinal Surgery, Xiangyang Central Hospital, Affiliated Hospital of Hubei University of Arts and Science, Xiangyang, Hubei, 441021, China, E-Mail: 3128572@qq.com

Keywords: Gastrointestinal stromal tumor; Ascending duodenal tumor; Leonardo's robot; End-to-side anastomosis; Tubular stapler

Copyright License: © 2025 Shengzhe Z, et al. This is an open-access article distributed under the terms of the Creative Commons Attribution License, which permits unrestricted use, distribution, and reproduction in any medium, provided the original author and source are credited.

<https://www.clinsurggroup.us>



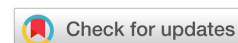

Case Report

RETRACTED: Total Robotic Resection of Ascending Duodenal Gastrointestinal Stromal Tumor using Tubular Stapler Anastomosis: A Case Report

Zuo Shengzhe¹, Jinhao Peng¹, Huang Guanda², Liao Xiaofeng^{2#} and Zhang Yongkang^{2*}

¹School of Medicine, Wuhan University of Science and Technology Wuhan, 430065, China

²Department of Gastrointestinal Surgery, Xiangyang Central Hospital, Affiliated Hospital of Hubei

This article retracted by the authors due to the discovery of specific issue. We sincerely apologize for any inconvenience this may cause to the readers and the scientific community.

RETRACTED